

SİNDİRİM SİSTEMİ

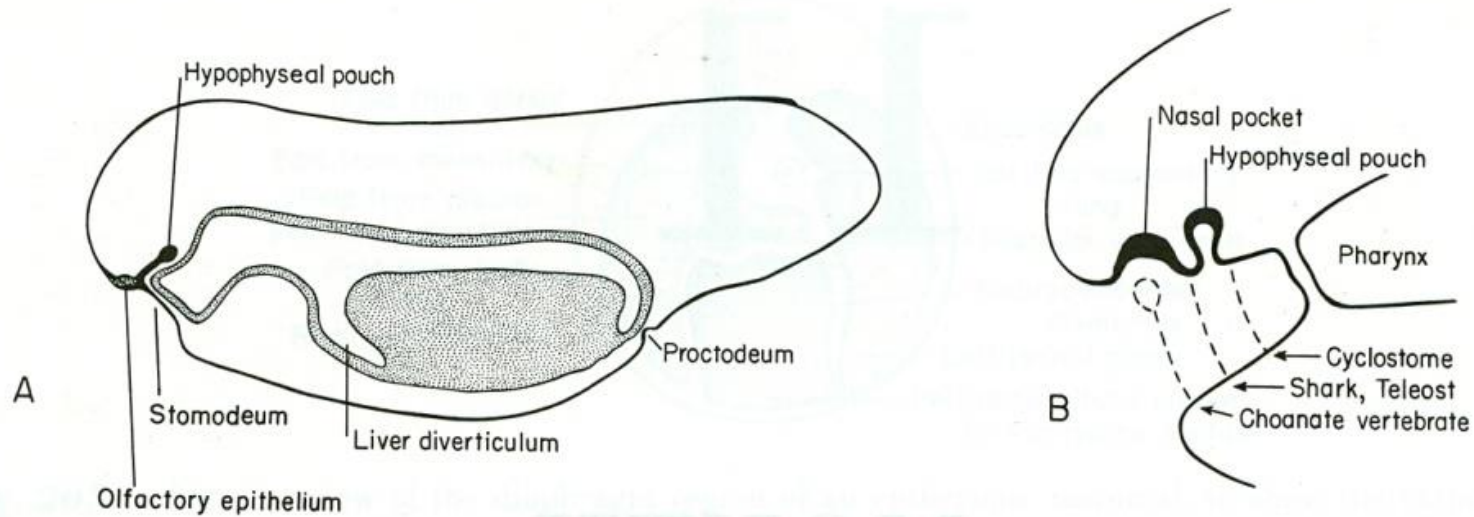

Fig. 206. *A*, Diagram of a larval amphibian (at about the stage of Fig. 70, *E*), in longitudinal section, to show the extent of the endoderm (stippled) and its relation to structures of the mouth region. *B*, Diagram to show the comparative position of the mouth margins in various types of vertebrates (cf. text).

Sindirim kanalının embriyonal gelişimi

Syclostomata – Ağız açık



Köpek balığı

Ağız ventral konumlu



Palamut – Ağız kapalı



Platypus – dudaklar hareketsiz



Beyaz balina – dudaklar hareketsiz



Amfibi ve Memelilerde oral boşluk ve yutak



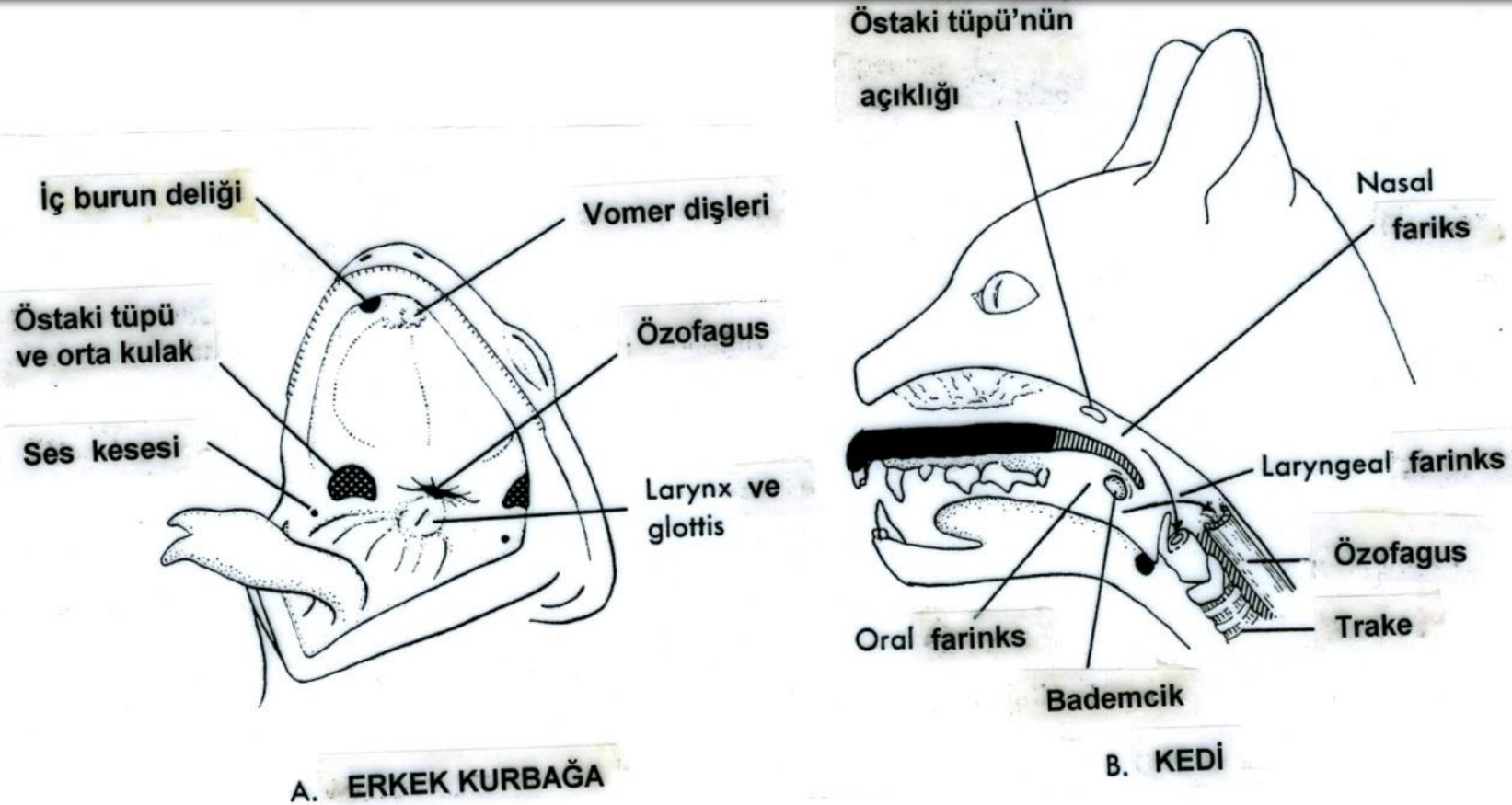

Şekil 7 - 4. Amfibi ve Memelilerde oral boşluk ve yutak. Sekonder damak sadece memelilerde var. Sekonder damağın kemiksi kısmı siyah ve yumuşak damak enine çizgili gösterilmiştir. Çapraz oklar besin ve hava'nın geçiş yollarını göstermektedir.

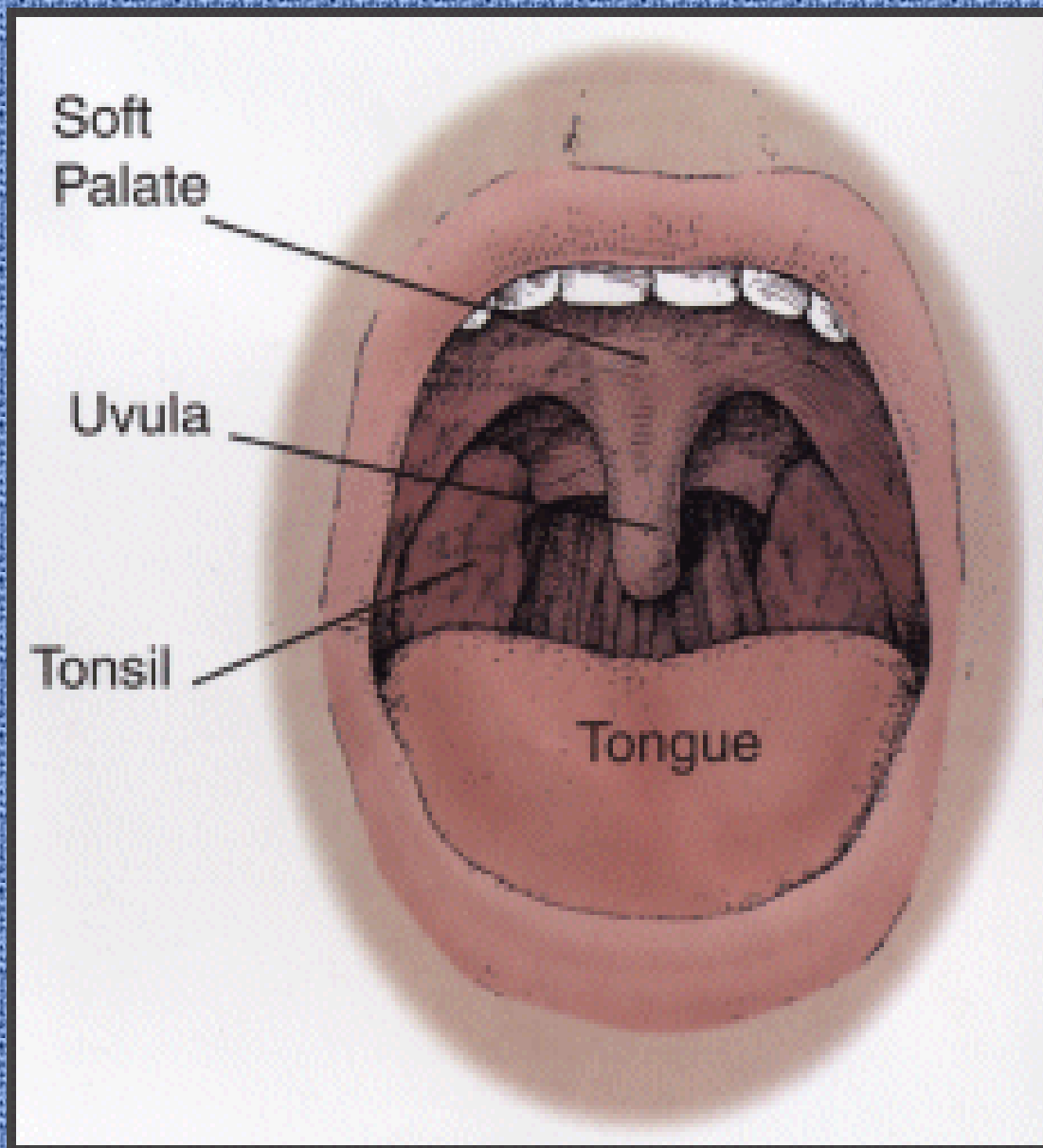

Uvula - insan

Hamster - vestibül



Kurbağada dil



Yılanlarda dil

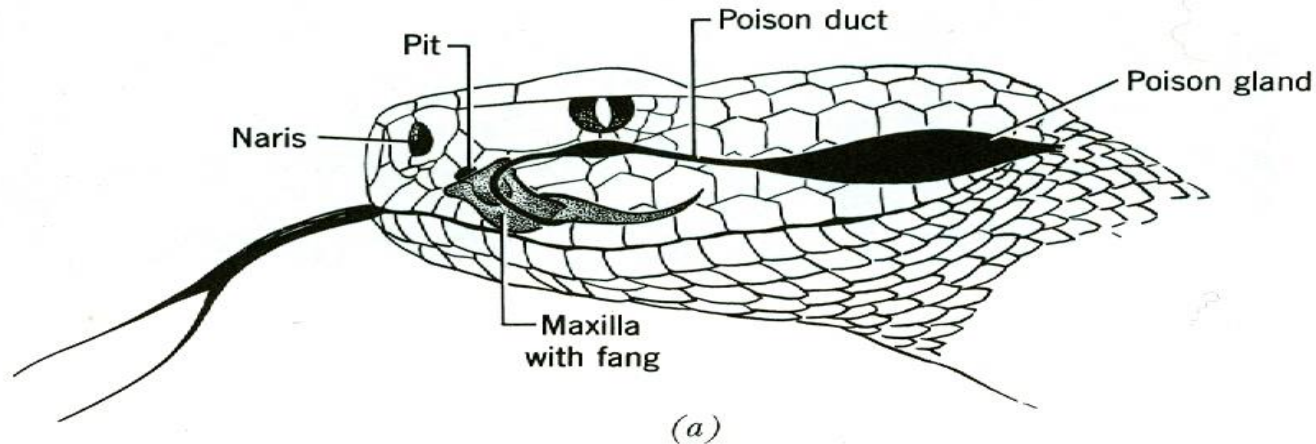

Figure 11. (a) Head of rattlesnake showing the position of the poison gland and duct and the maxilla and fang; (b) Head of a cottonmouth moccasin, with the poison gland and duct dissected. (Drawn by R. Beach. Courtesy of Drs. J. F. Germaro, Jr., P. J. Squicciarni, and N. J. Rohan, University of Florida.)



Ağaçkakan- hareketli dil



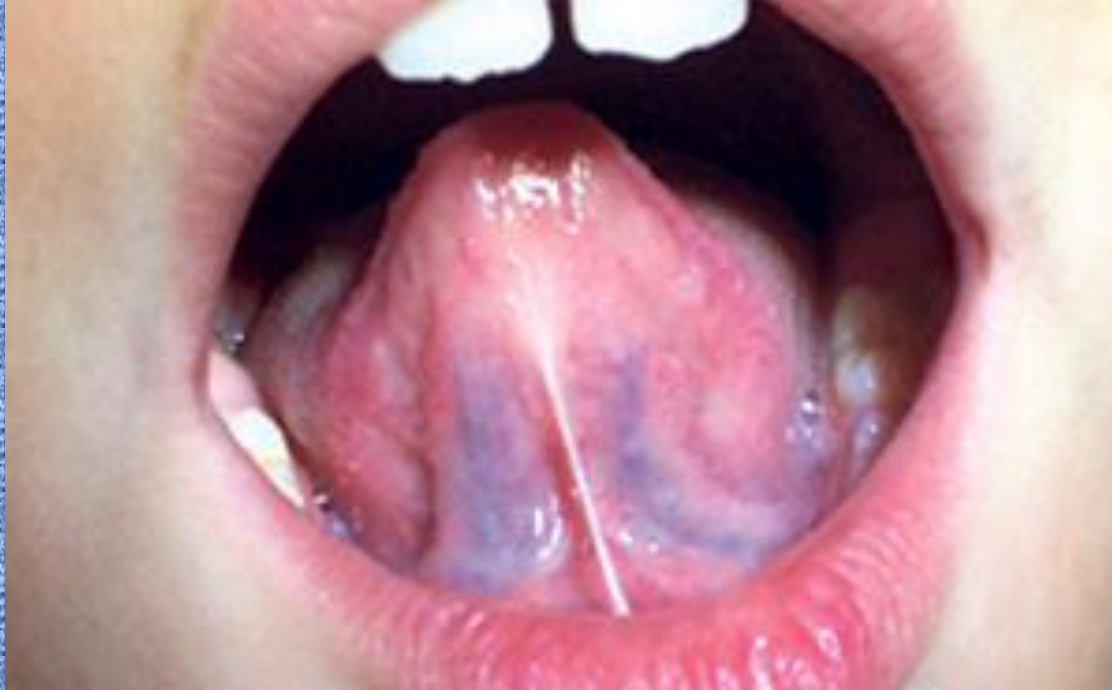

Frenulum - insan

inek dili

Köpek dili



REPLAY

Reptil ve Memelilerde oral bez tipleri



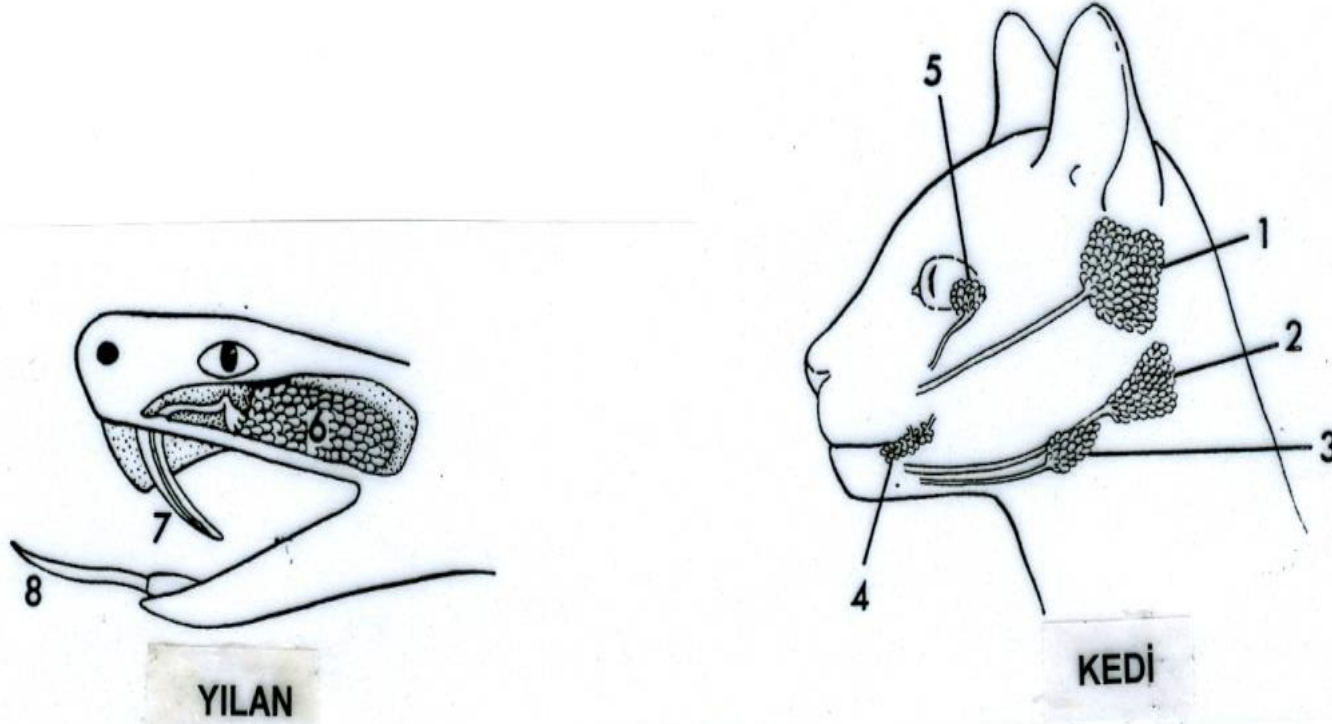

Şekil 7 - 3. Bir reptil ve bir memelide oral bezler. Kuşların büyük oral bezleri yoktur. 1 - 5, parotid, submandibular, sublingual, molar ve infraorbital tükürük bezleri (sırasıyla); 6, çingiraklı yilanda zehir bezi; 7, zehir dişi; 8, dil.

Köpekte büyük tükürük bezleri

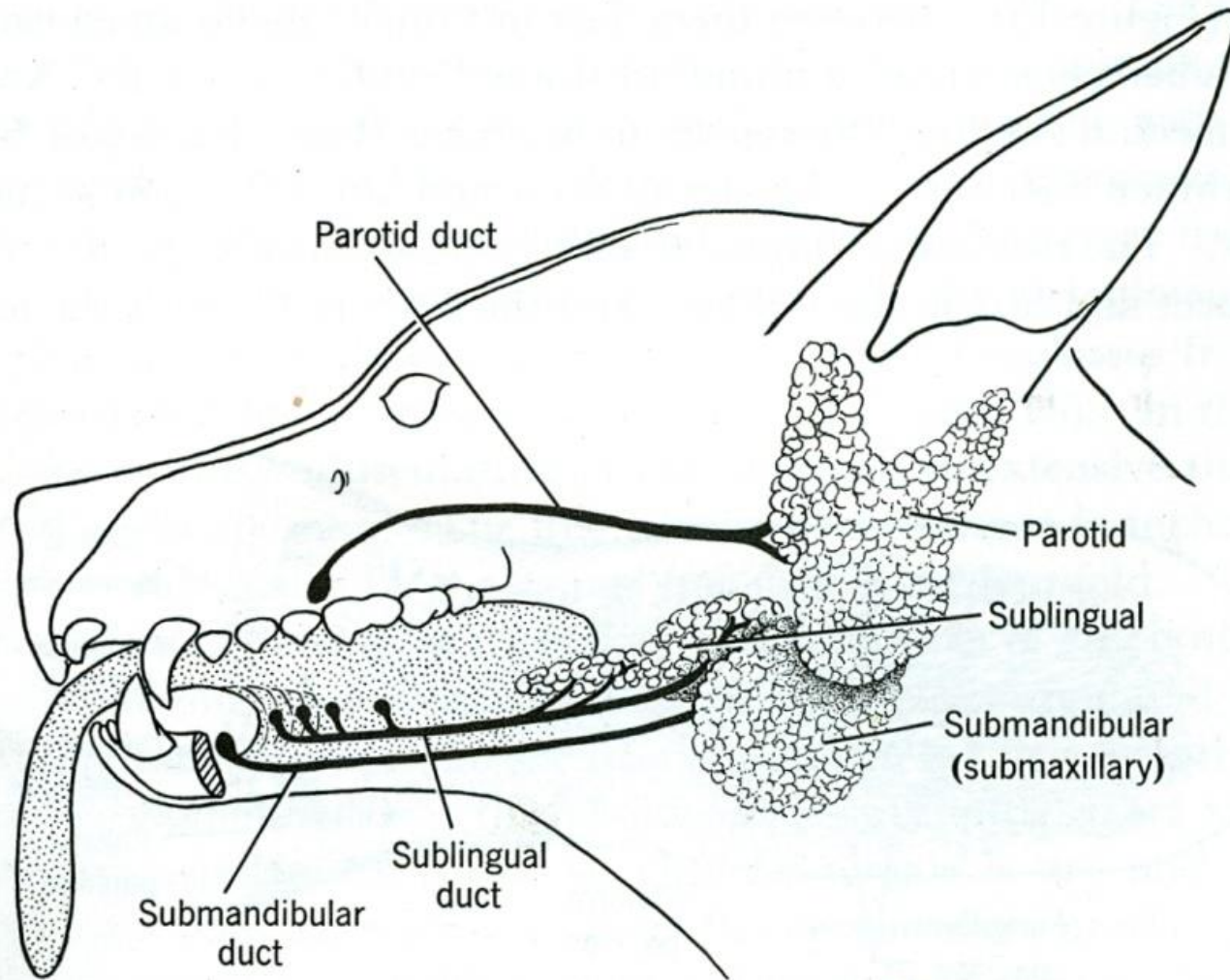

Figure 13. The major salivary glands of a dog.



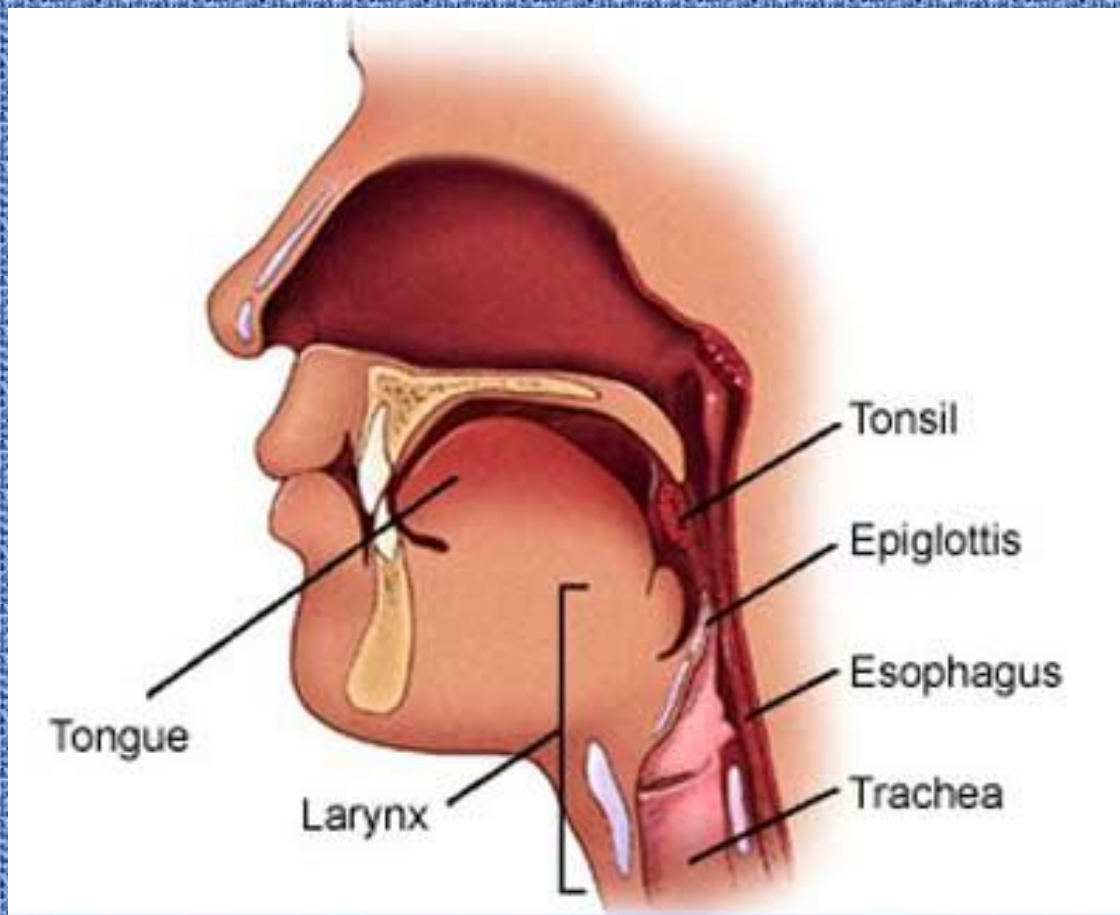

Epiglottitis



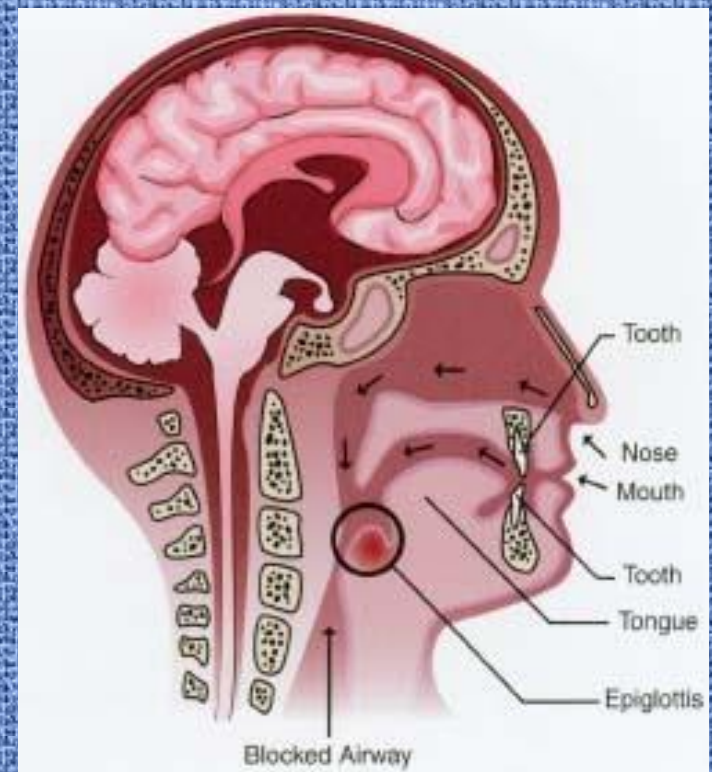

Omurgalılarda sindirim kanal tipleri



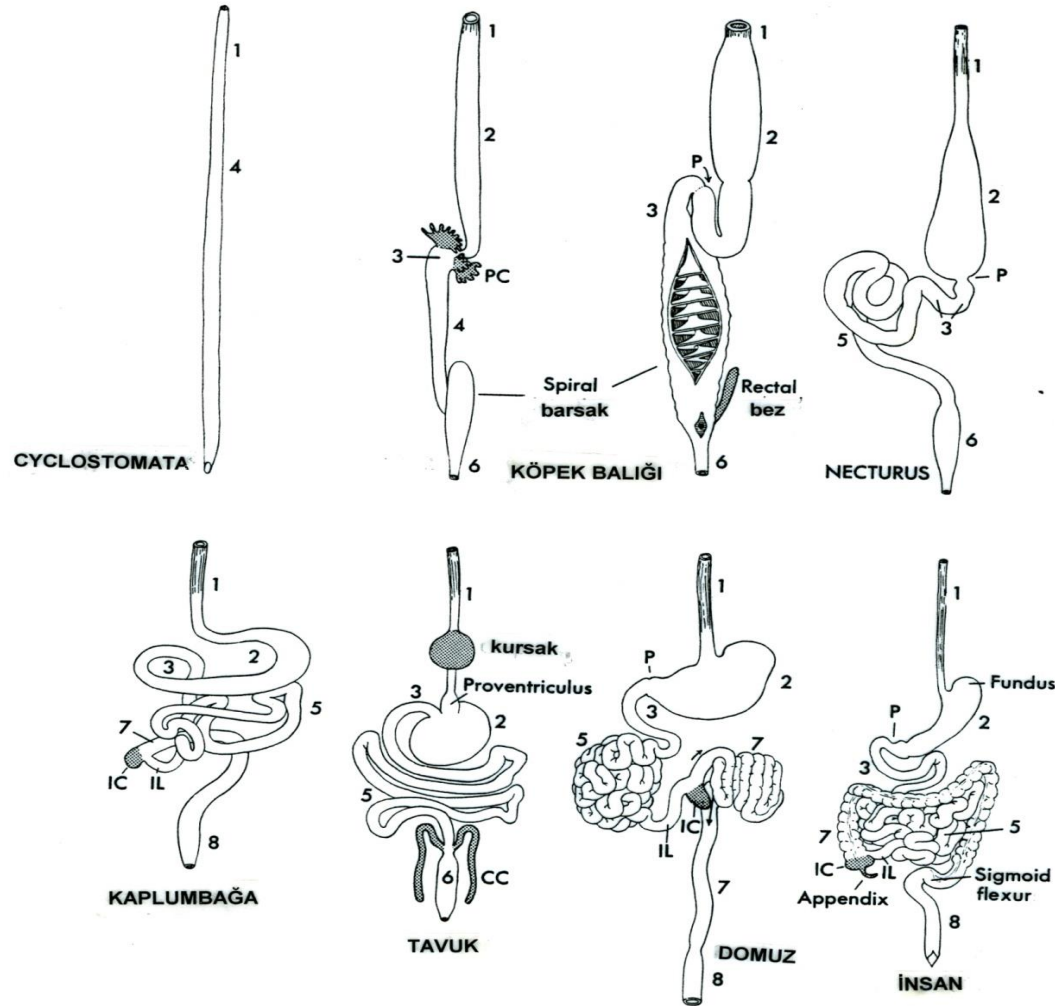

Şekil 7 - 1. Birkaç omurgalıda sindirim kanalı. 1, Özofagus; 2, mide; 3, duodenum; 4, barsak; 5, ince barsak; 6, kalın barsak; 7, kolon; 8, rektum; CC, kuşlarda çift çekumlar; IC, ileokolik çekum; IL, ilyum; P, pylorik sfinkter; PC, pylorik çekum. Tüm çekumlar gri olarak gösterilmiştir.

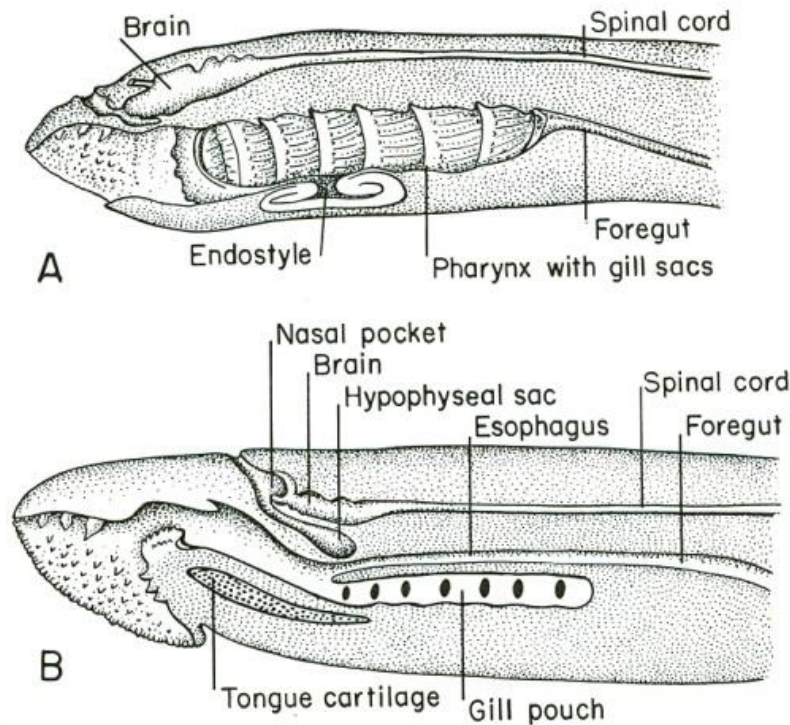

Fig. 231. Sagittal sections of *A*, the ammocoete larva of a lamprey; *B*, adult lamprey; to show especially the division of the adult pharynx into two parts. The endostyle of the larva becomes the thyroid gland of the adult (not shown). (After Goodrich.)

Özofagus – Agnatha (Petromyzon)

Kuřlarda Sindirim Sistemi



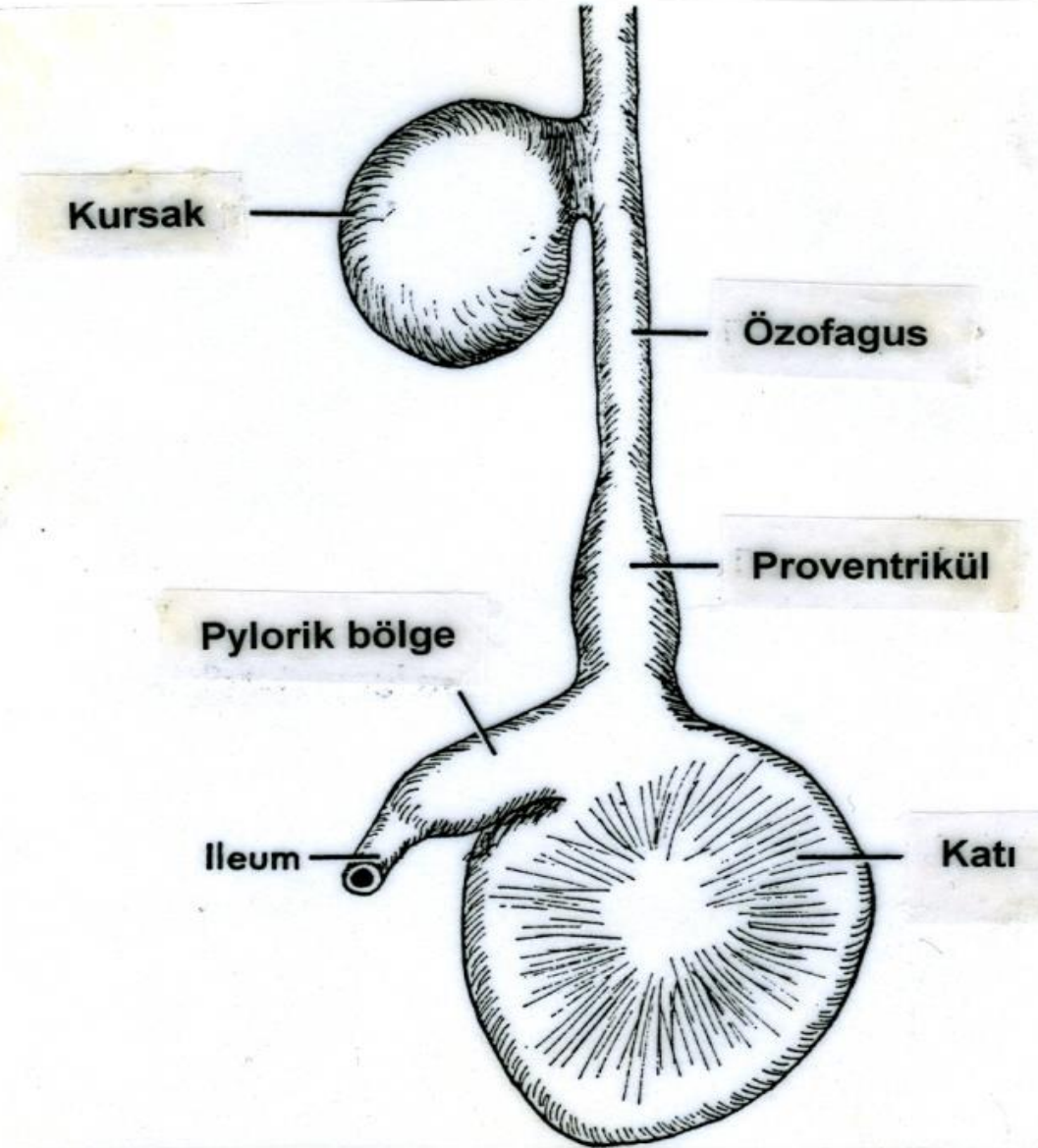

Şekil 7 - 5. Tohum tanesi yiyen kuřlarda kursak, özofagus ve mide.

Kuřlarda Sindirim Sistemi

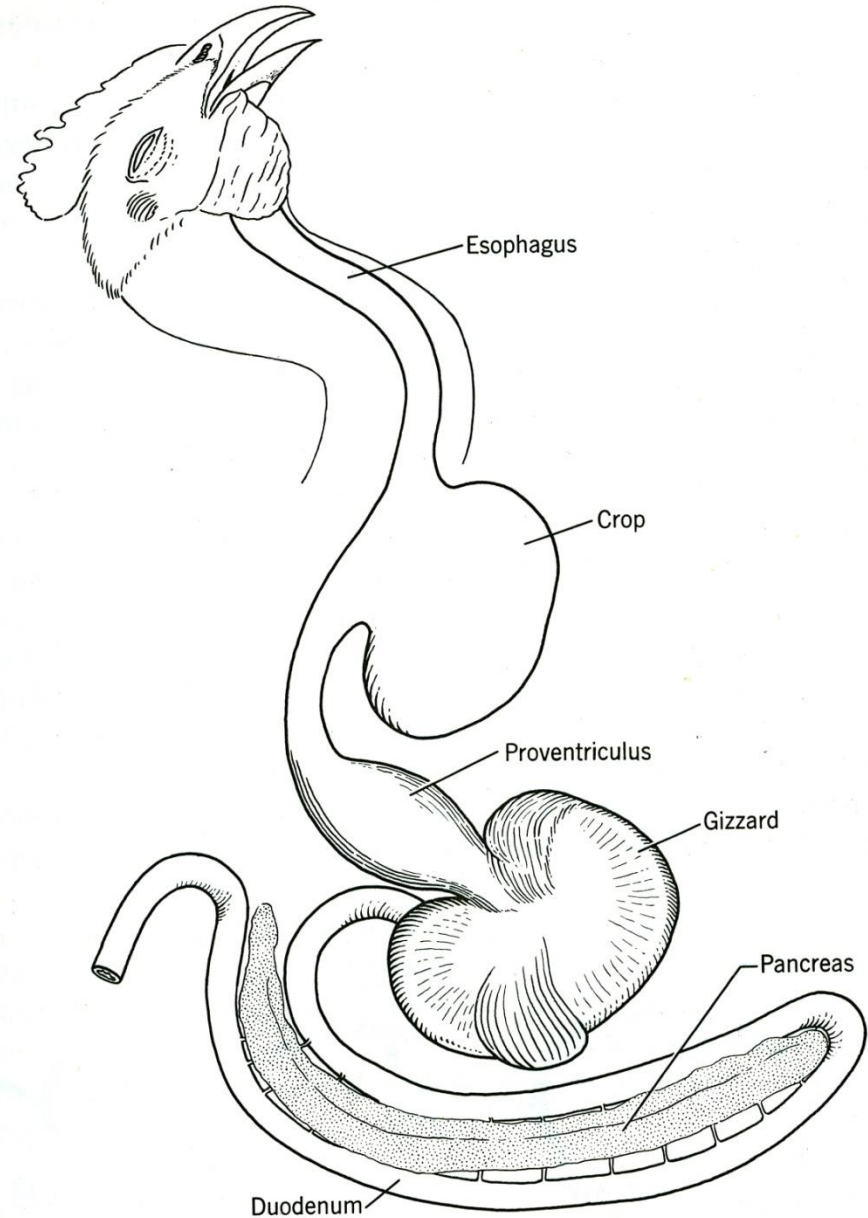

Figure 18. The anterior part of the digestive tract of a hen.

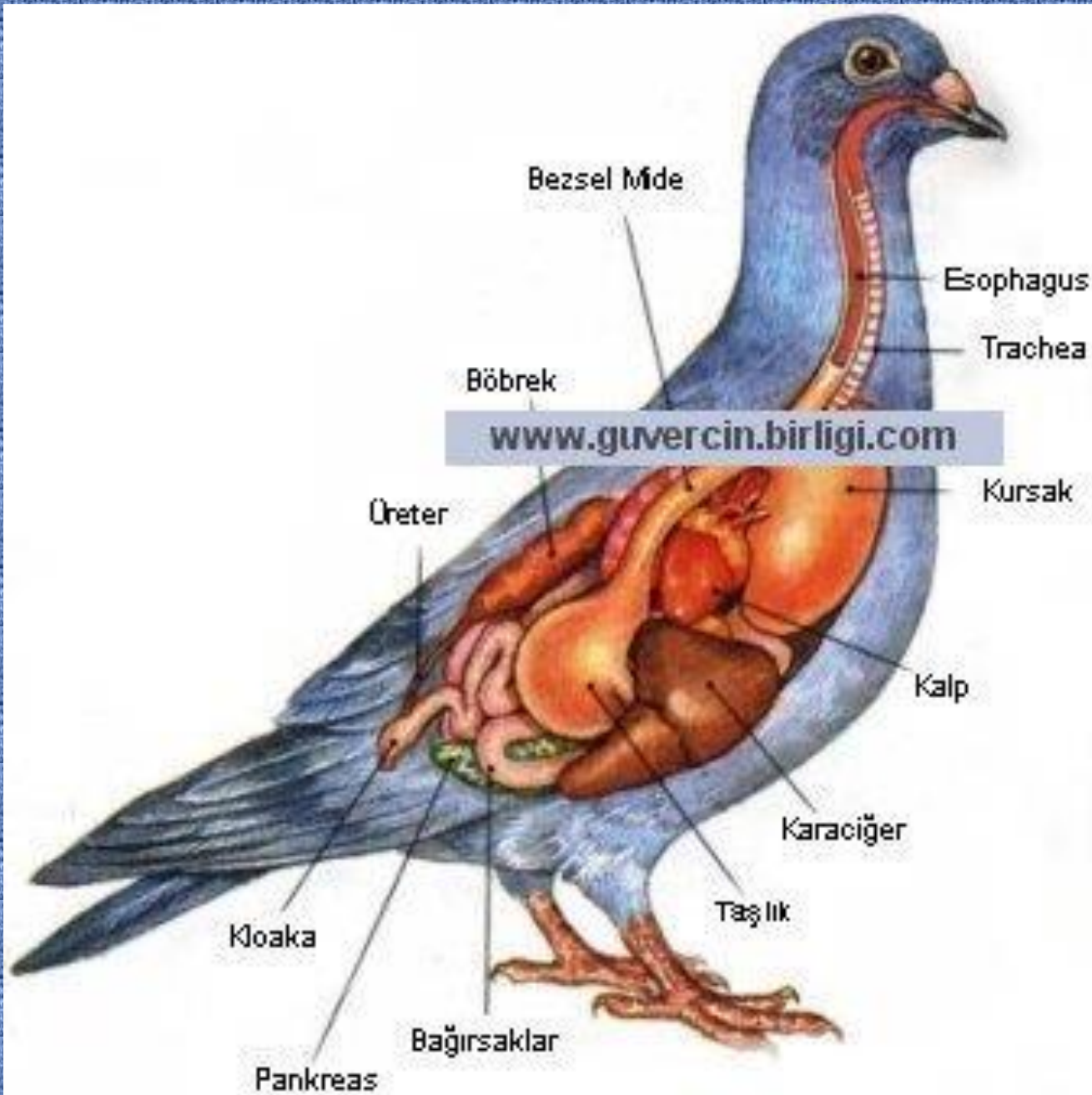

Karaciğer, pankreas, dalak ve midenin gelişimi



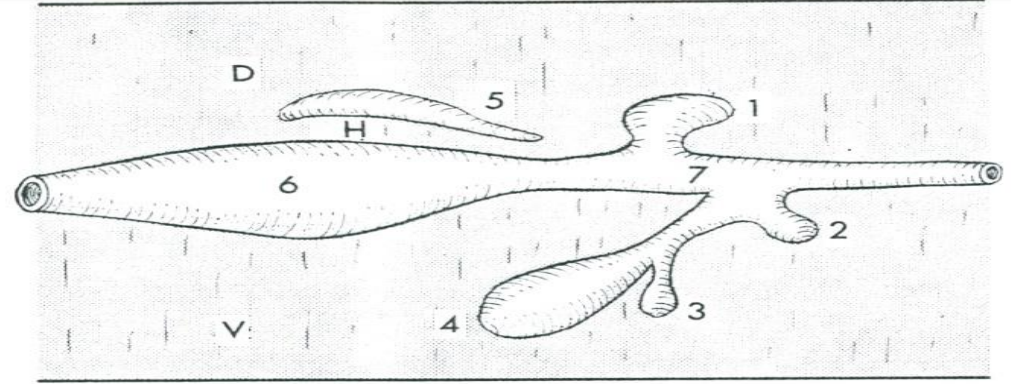

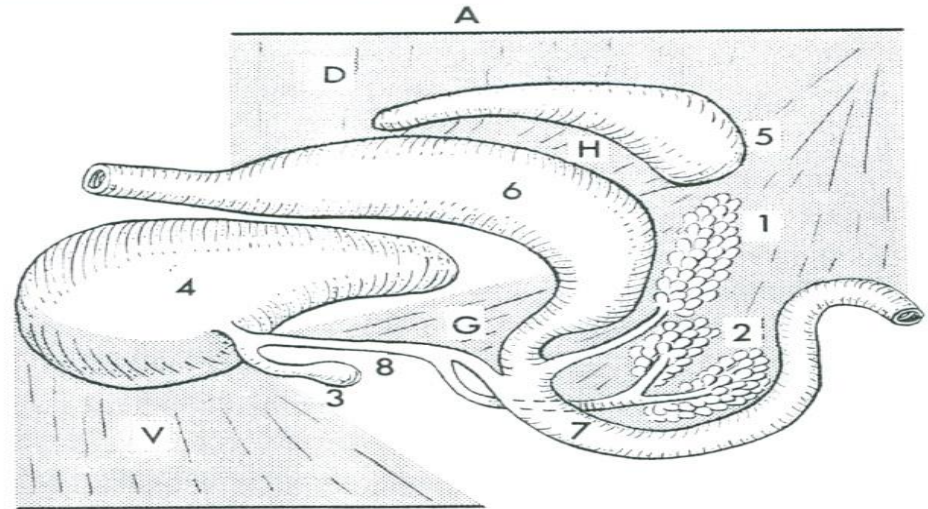

Şekil 7 - 10. Karaciğer, pankreas, dalak, mide ve ilgili mezenterlerin gelişimi. A, erken safhalar. 1, Dorsal pankreatik tomurcuk; 2, ventral pankreatik tomurcuk; 3, safra kesesi; 4, A da karaciğer tomurcuğu ve B de karaciğer; 5, dalak; 6, mide; 7, duodenum; 8, müşterek safra kanalı. D, Dorsal mezenter; G, küçük omentum; H; gastrosplenik ligament; V, ventral mezenter (B de falsiform ligament olarak kalır).

Teleostlarda sindirim kanalı



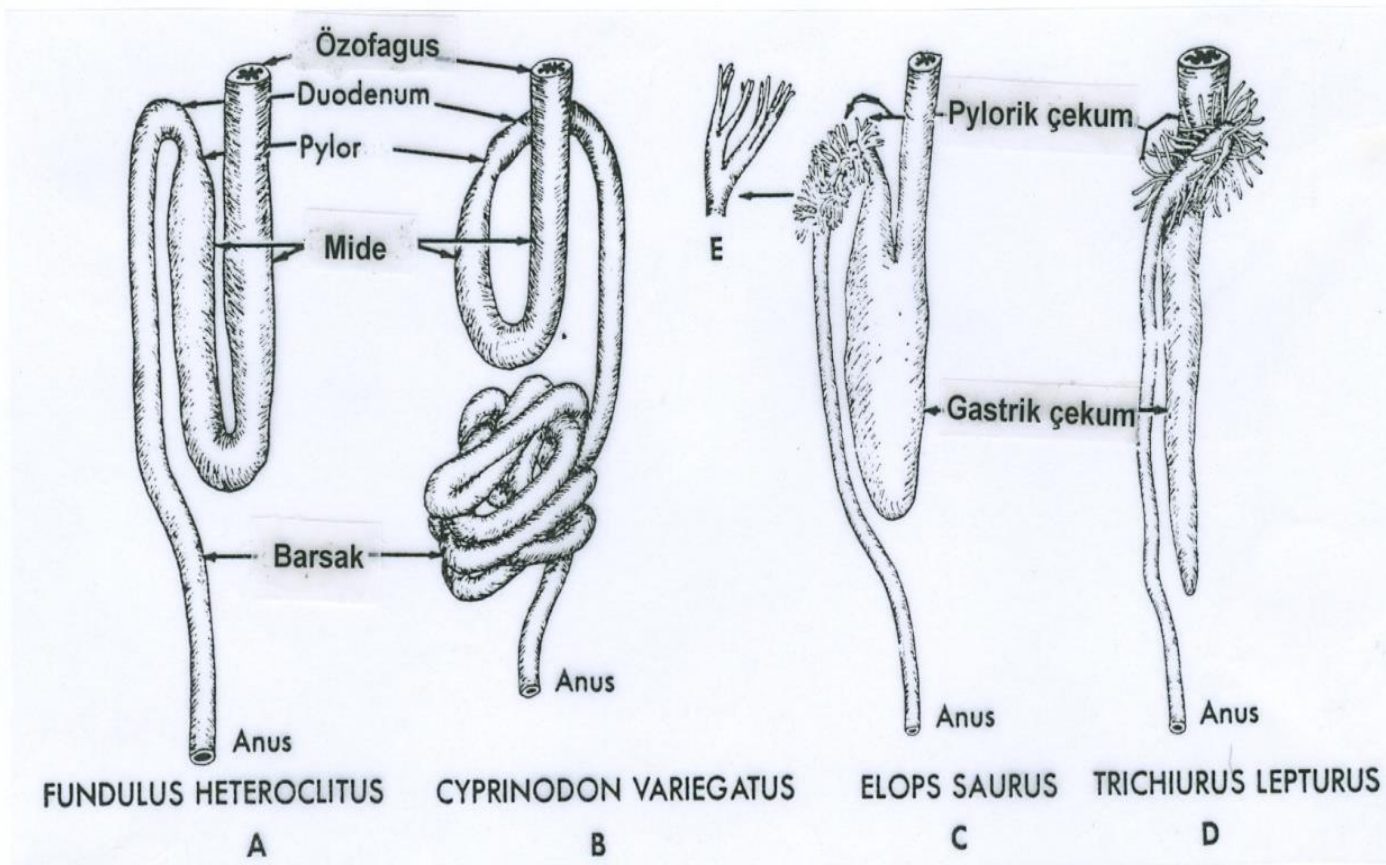

Memelilerde mide ventral görünümü

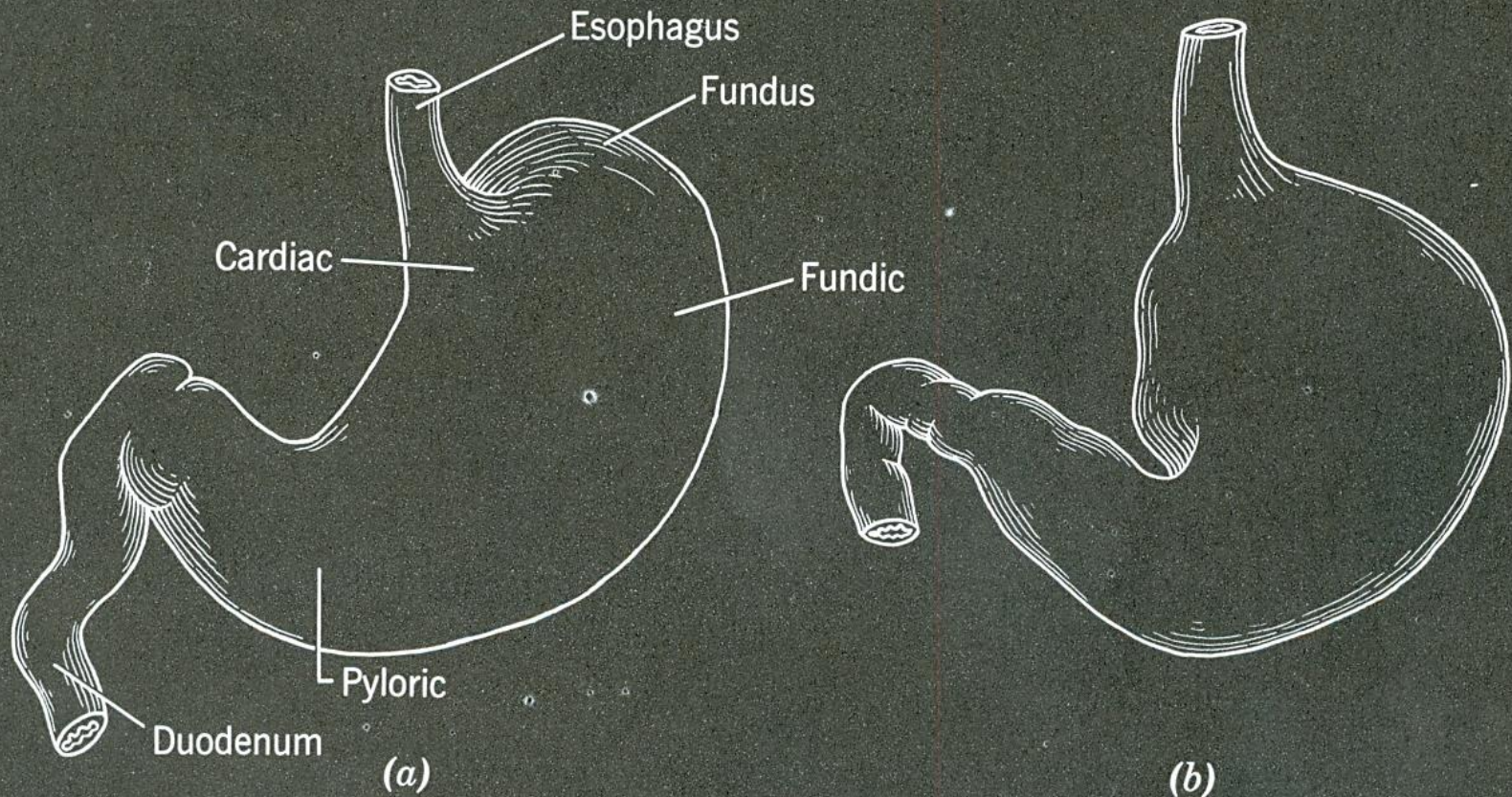

Figure 19. Ventral view of the stomach: (a) man; (b) cat.

Geviş getiren memelilerde mide



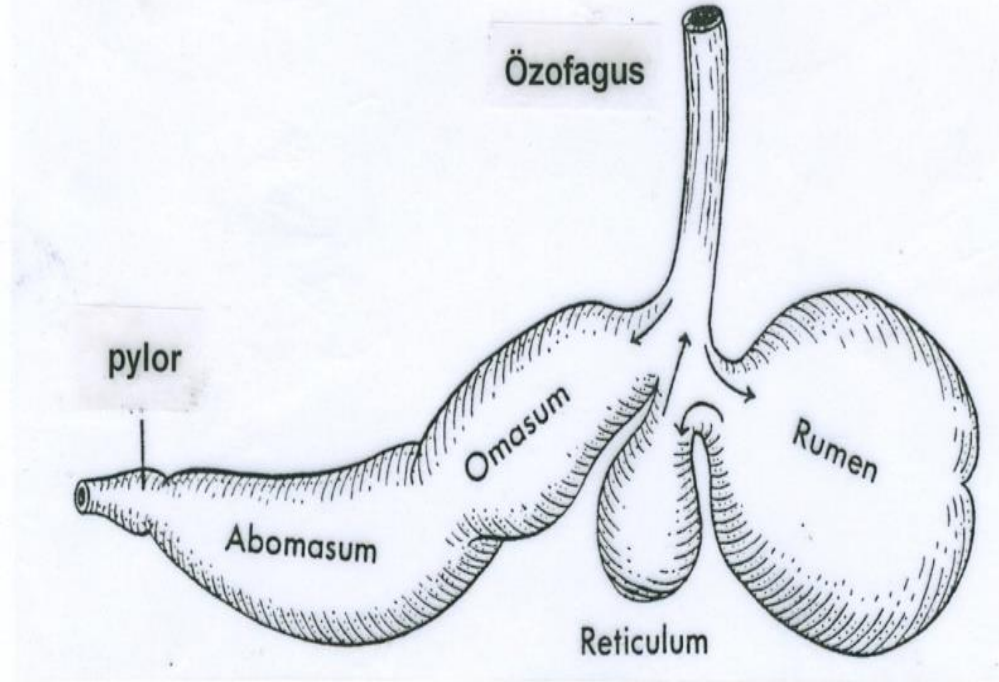

Şekil 7 - 8. Geviş getiren memelilerin midesi. Oklar besinin izlediği yolu göstermektedir.

Mide ışık mikroskobu görünümü



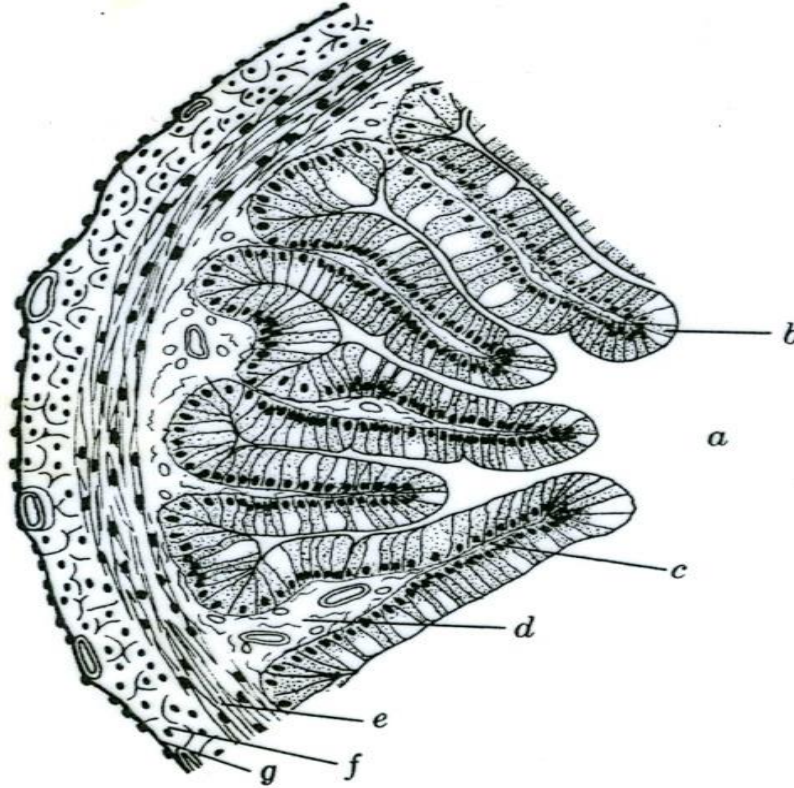

Şekil 7 - 2. Mide duvarından enine kesit. a, Lümen; b, yüzey epiteli; c, lamina propria ve muskularis mukoza; d, submukoza; e, düz kas lifli halka tabaka; f, düz kas lifi boyuna tabaka; g, visseral periton.

Memelilerde Mide Tipleri



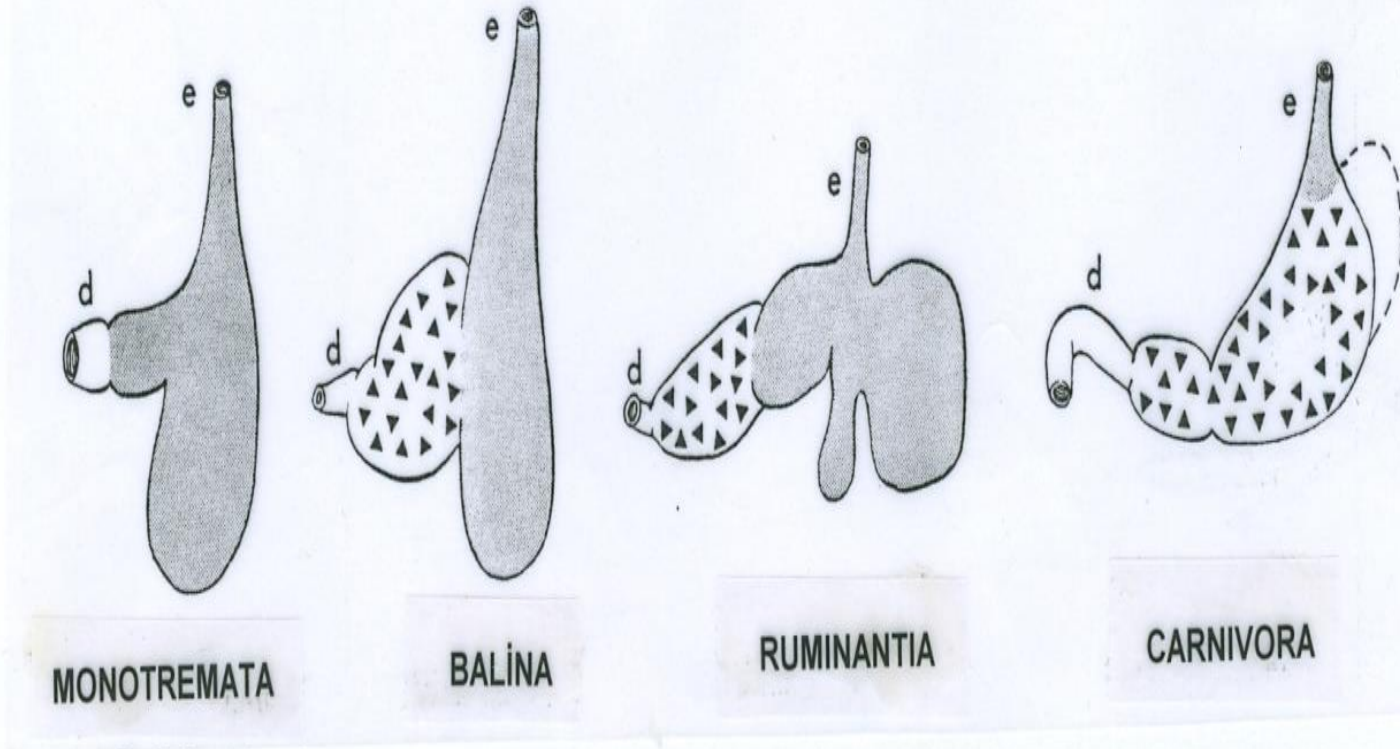

Şekil 7 - 6. Bazı memelilerin midelerinde tipik gastrik bezlerin (üçgen şeklinde) ve özofagustakine benzer epitelin (gri renkli) dağılımı .

Balıklarda Pilorik Çekum

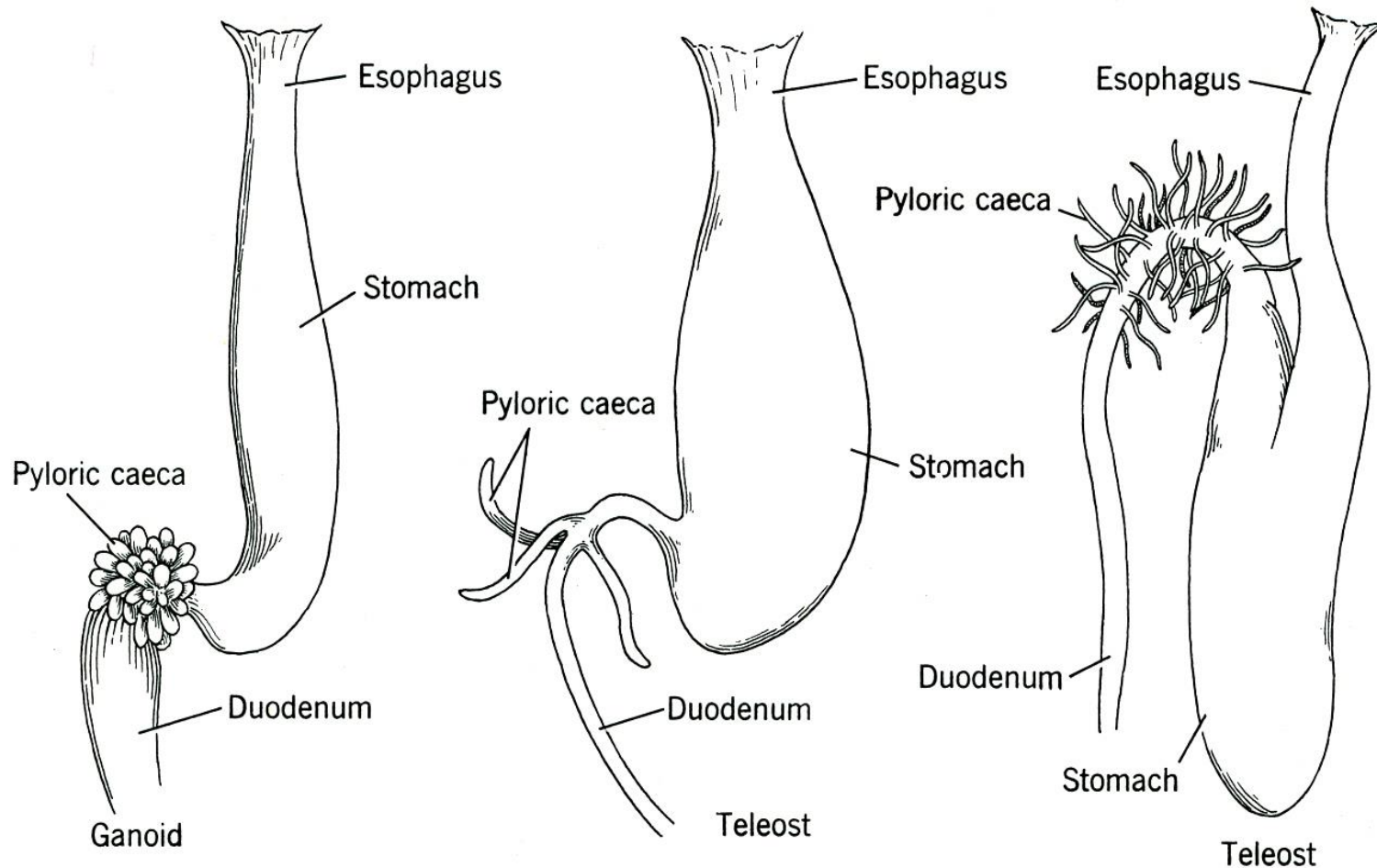

Figure 24. Pyloric caeca in fishes.

Tavşanda iliokolik bölge



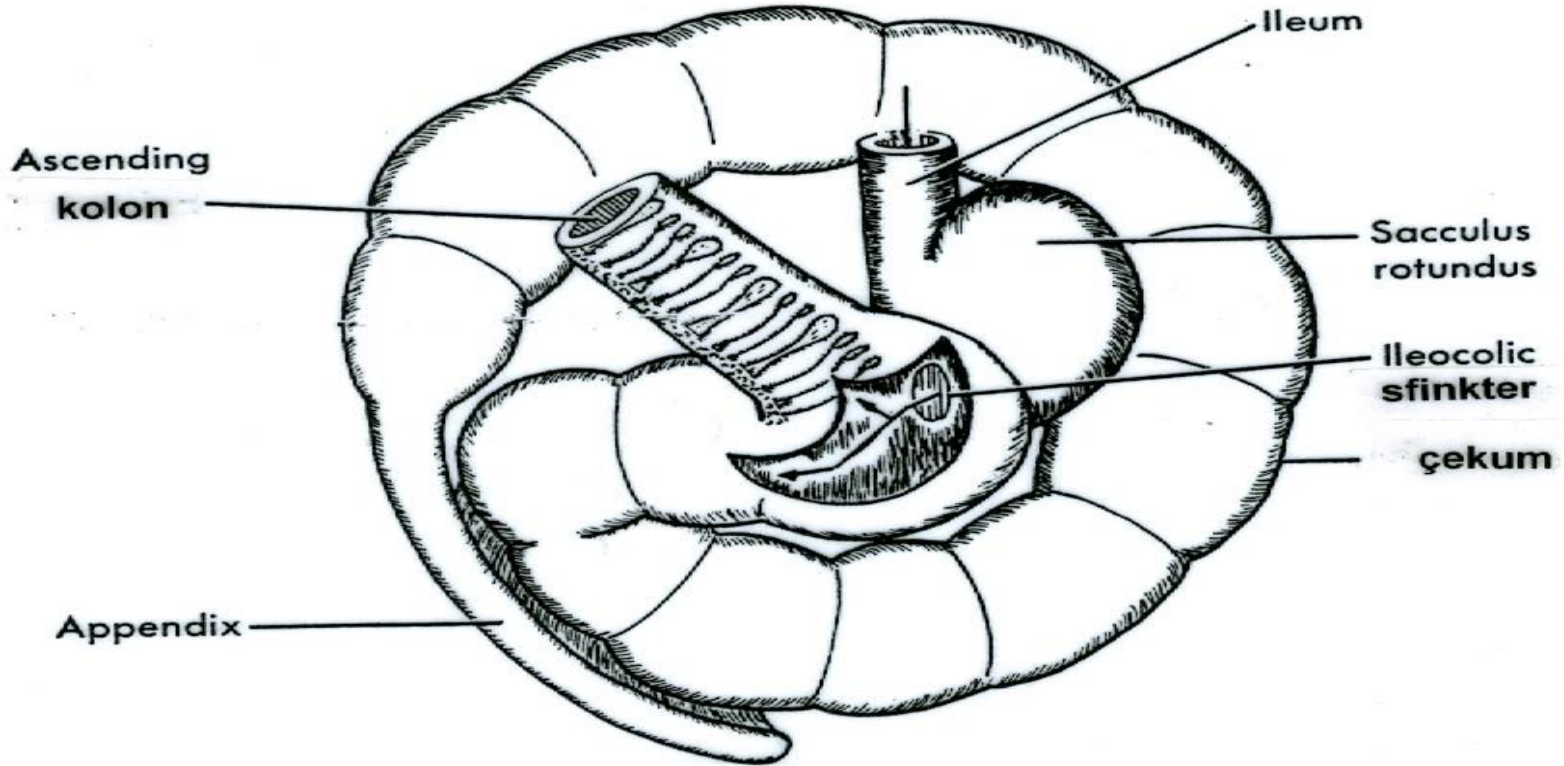

Şekil 7 - 9. Tavşanda ileokolik bölge, çekum ve kör barsak.

Kuşlarda Kolik Çekum

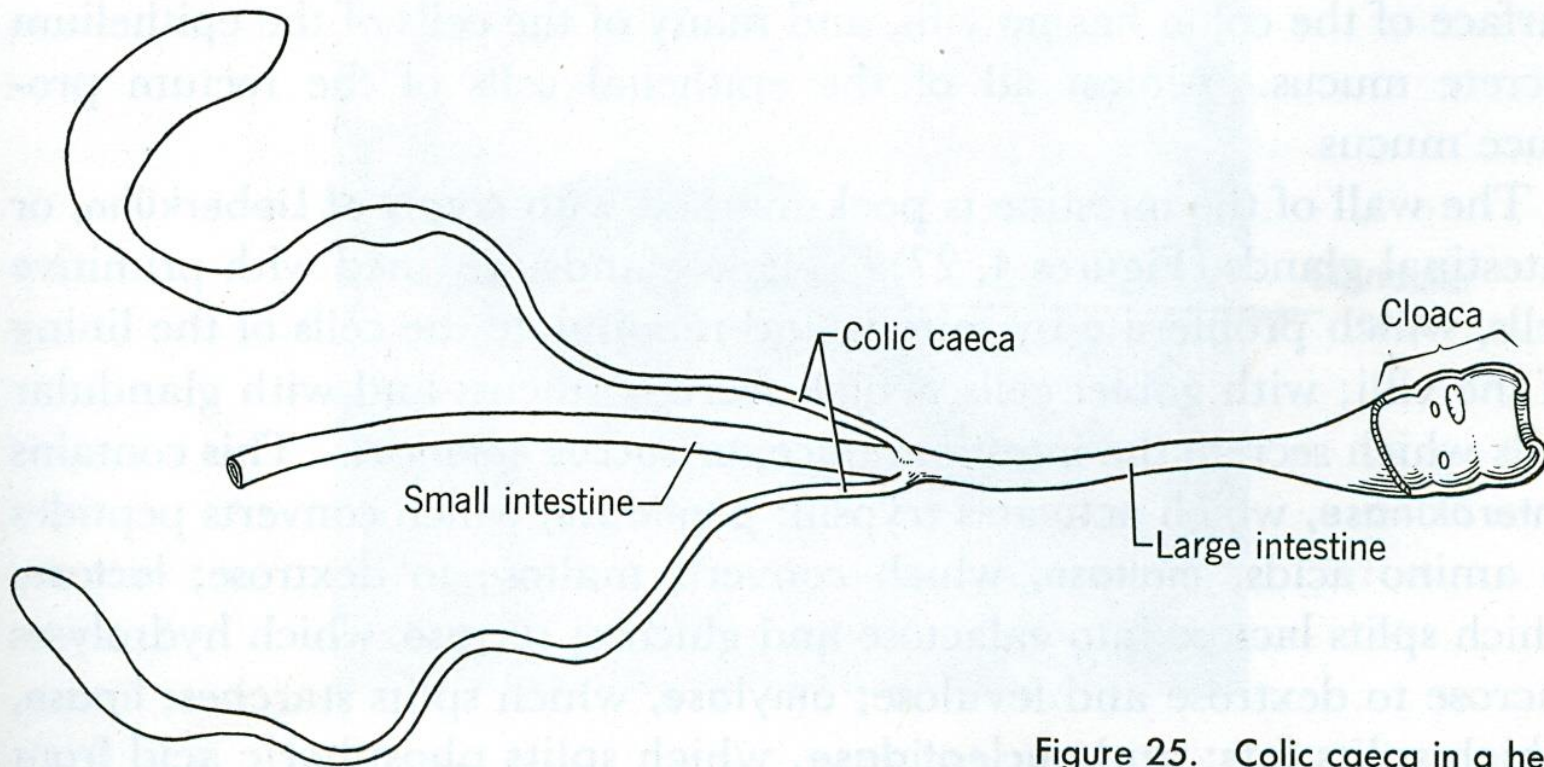

Figure 25. Colic caeca in a hen.

İnsanda Karaciğer ve Safra Kesesi

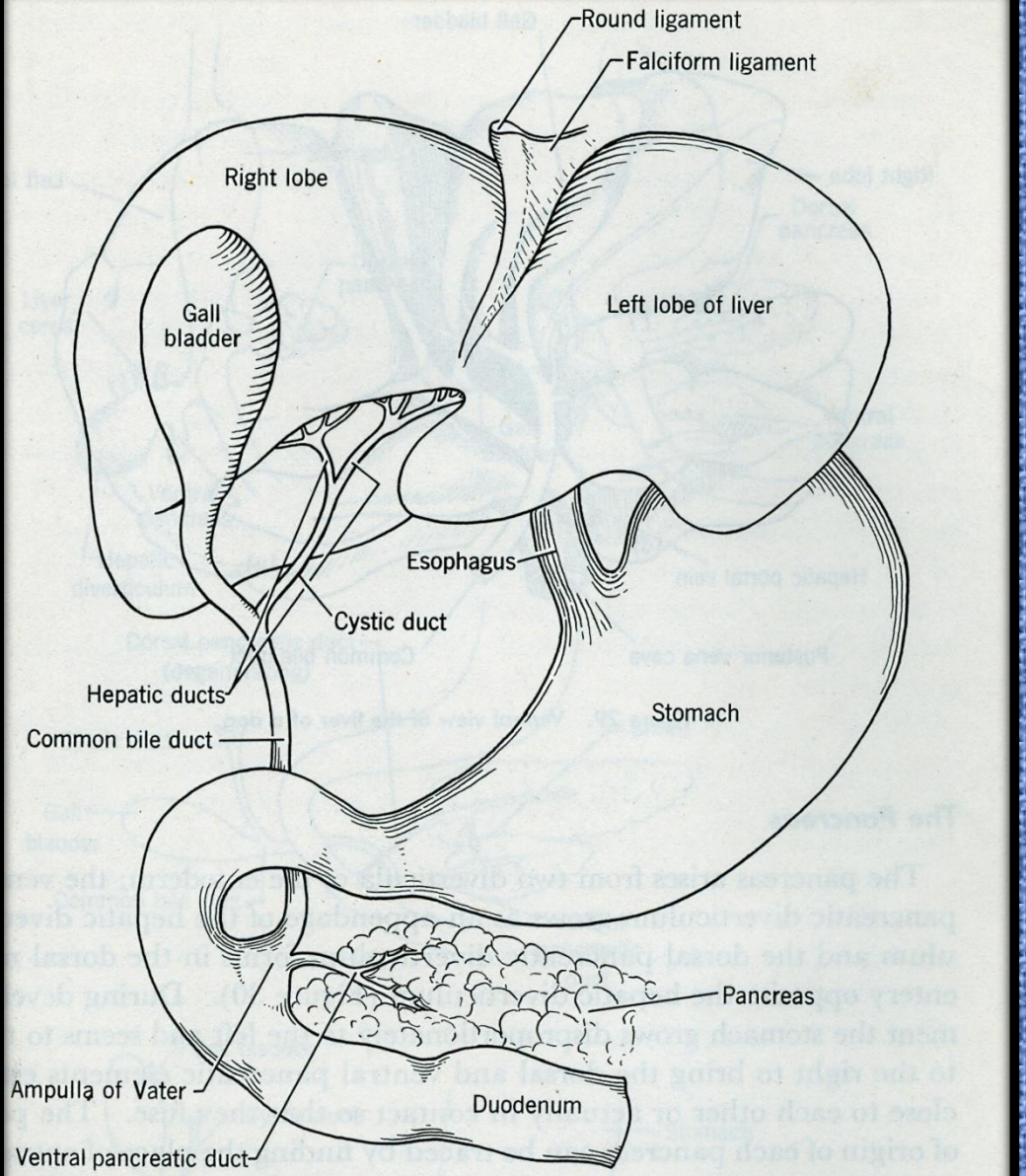

Figure 28. Liver and gall bladder of man.

Karaciğer



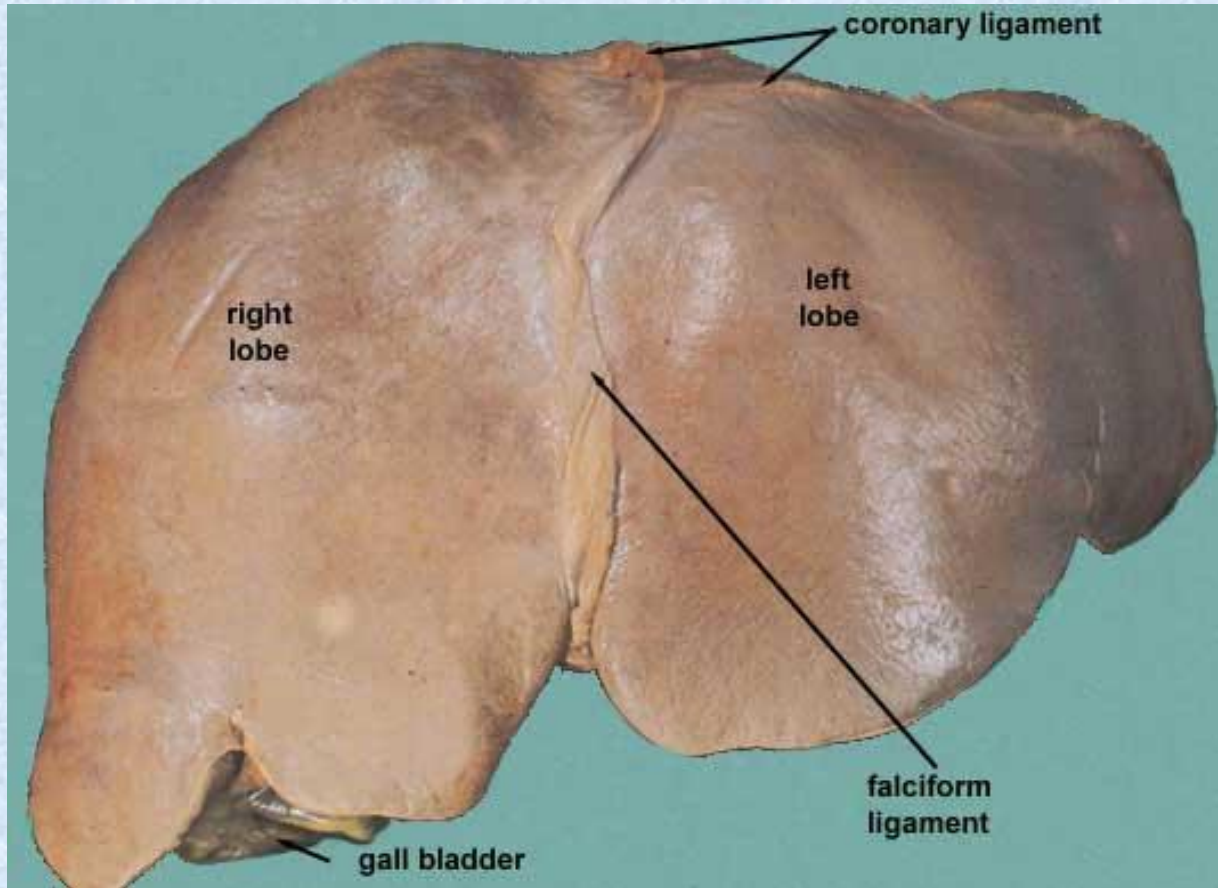

Falciform ligament : Karaciğeri anterior vücut duvarına bağlar

Karaciğer



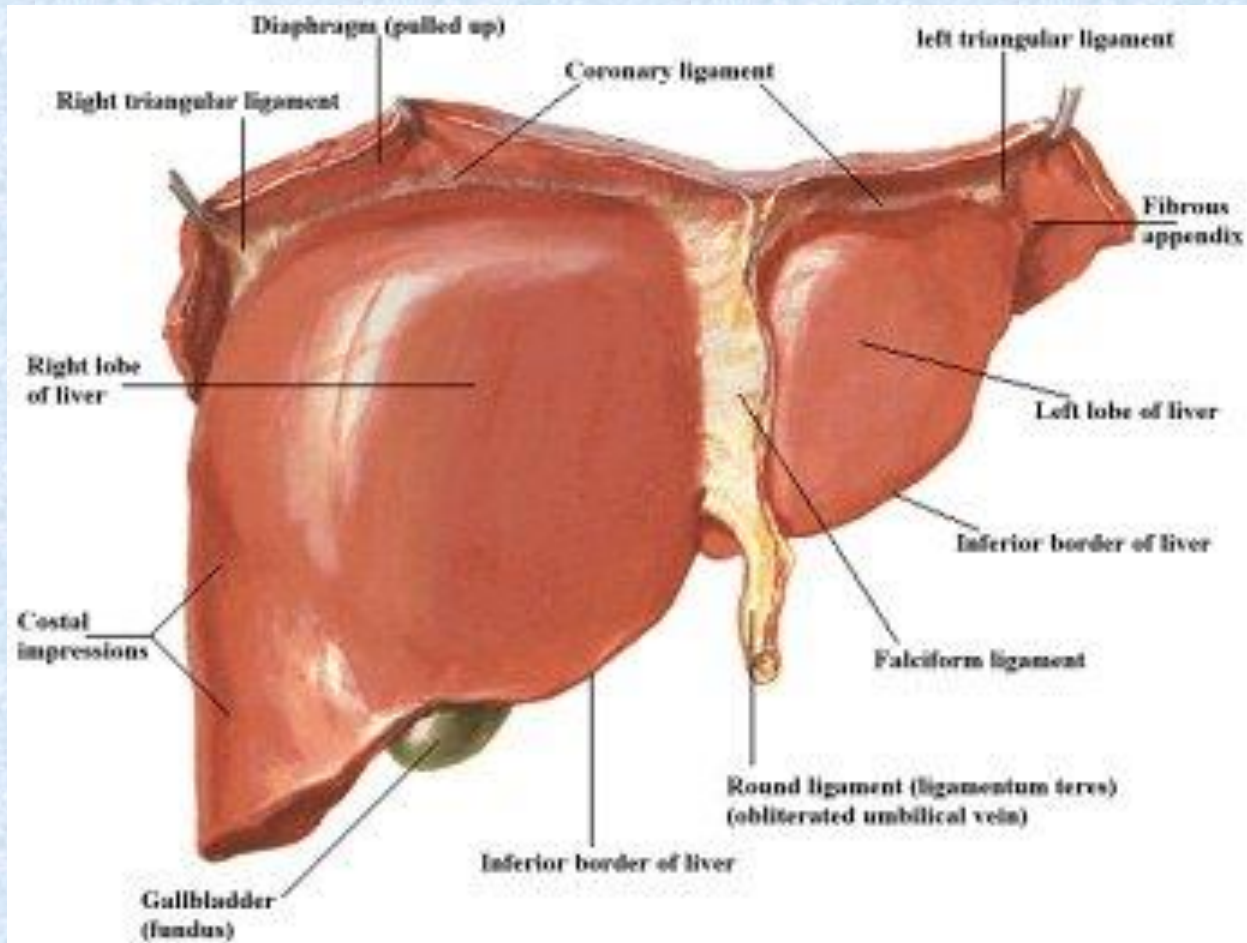

Coroner ligament : karaciğeri diyaframın inferiörüne bağlar

Memelilerde Pankreas

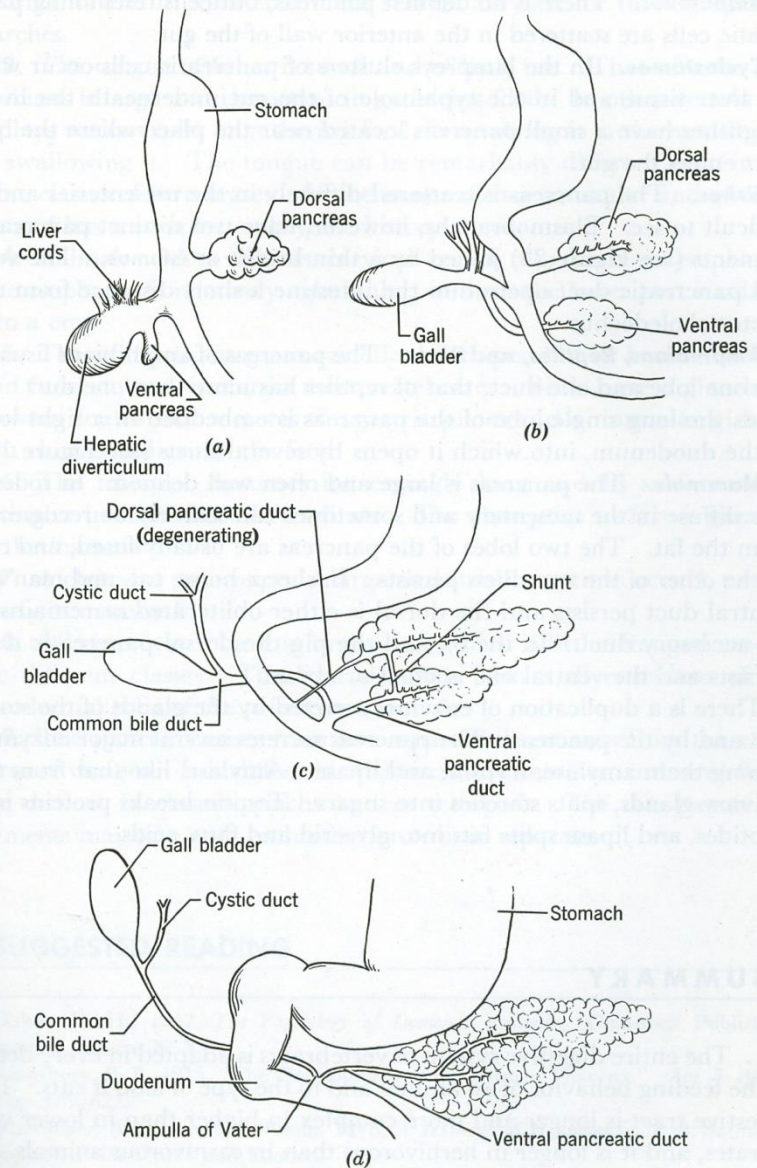

Figure 30. Progressive stages in the development of the pancreas in a mammalian embryo: (a) (b) and (c) show the gradual rotation of the stomach to the right and the coming together and fusion of the pancreatic elements; (d) the adult pattern.

Pankreas

